

# **University of Huddersfield Repository**

Rippon, Mark, Ousey, Karen, Rogers, Alan and Atkin, Leanne

Wound hydration versus maceration: understanding the differences

# **Original Citation**

Rippon, Mark, Ousey, Karen, Rogers, Alan and Atkin, Leanne (2016) Wound hydration versus maceration: understanding the differences. Wounds UK, 12 (3). pp. 62-68. ISSN 1746-6814

This version is available at http://eprints.hud.ac.uk/id/eprint/29675/

The University Repository is a digital collection of the research output of the University, available on Open Access. Copyright and Moral Rights for the items on this site are retained by the individual author and/or other copyright owners. Users may access full items free of charge; copies of full text items generally can be reproduced, displayed or performed and given to third parties in any format or medium for personal research or study, educational or not-for-profit purposes without prior permission or charge, provided:

- The authors, title and full bibliographic details is credited in any copy;
- A hyperlink and/or URL is included for the original metadata page; and
- The content is not changed in any way.

For more information, including our policy and submission procedure, please contact the Repository Team at: E.mailbox@hud.ac.uk.

http://eprints.hud.ac.uk/

#### Wound Hydration versus Maceration: Understanding the Differences

# Authors

<sup>1</sup>·Mark G. Rippon PhD., Visiting Clinical Research Fellow. <sup>1</sup>·Karen Ousey PhD., Professor of skin integrity. <sup>2</sup>Alan A. Rogers BSc. (Hons), Independent Wound Care Consultant. <sup>1</sup>Leanne Atkin, Lecturer Practitoner/Vascular Nurse Specialist

1. School of Human and Health Sciences, Institute of Skin Integrity and Infection Prevention. University of Huddersfield. Queensgate Huddersfield

2. Independent Wound Care Consultant, Flintshire

**Abstract:** This article provides an explanation and visual demonstration of the differences between the pathology and presentation of hydration versus maceration in wounds. This is described in order that the clinician can distinguish between the two and optimise wound treatment.

**Key Words:** wound bed preparation, devitalised tissue, debridement, de-sloughing, hydration, hyper-hydration; maceration

**Conflict of interest:** This paper was supported by Paul Hartmann Ltd. MGR, KO and AAR have provided consultative services to Paul Hartmann Ltd.

## **Correspondence:**

Alan Rogers, 23 Wood Lane, Holywell, Flintshire, CH8 HU; email: <u>alan@woundcaresol.co.uk</u>; Tel: 01352711347

**Abstract:** This article provides an explanation and visual demonstration of the differences between the pathology and presentation of hydration versus maceration in wounds. This is described in order that the clinician can distinguish between the two and optimise wound treatment. **Key Words:** wound bed preparation, devitalised tissue, debridement, de-sloughing, hydration, hyper-hydration; maceration

**Conflict of interest:** This paper was supported by Paul Hartmann Ltd. MGR, KO and AAR have provided consultative services to Paul Hartmann Ltd.

Background: All biological processes require water and it is essential for maintaining homeostasis (El-Sharkawy et al, 2015). Water is a universal solvent, a mediator of life's chemical reactions, and has a structure unlike that of any other liquid (Pohorille and Pratt, 2012). From the time that primeval species ventured from the oceans to live on land, a major key to survival has been the maintenance of hydration. Without water, humans can only survive for a few days. Once living organisms ventured from the oceans onto land, the uptake and retention of water were key to their survival. As a consequence the development of a barrier (the skin) to water loss was important in order to prevent tissue desiccation of the organism, water is also essential for the normal functioning and maintenance of healthy skin (Verdier-Sévrain and Bonté, 2007). Damage to the skin requires an immediate and co-ordinated repair response to prevent further damage to the organism in terms of fluid loss, pathogenic ingress and functional re-establishment (Rosińczuk et al, 2016). This healing process is initiated to firstly physically plug the wound and then to remodel the damaged tissue via a series of closely co-ordinated steps, ultimately leading to the restoration of the barrier and physiological process that the skin undertakes (Bíró and Harder, 2016). The hydration balance of the skin is crucial for its normal functioning and once breached, the breakdown of the skin barrier and the exposure of the sub-epidermal structures to the external environment presents challenges to these tissues to maintain a balanced hydration level (Kruse et al, 2015).

**Hydration and the healing process**: Hydration is important to the wound healing process, this was elegantly demonstrated by George Winter who identified that wounds exposed to the air and allowed to dry healed poorly, but that wounds managed in a moist environment showed better healing (Winter, 1962,1963; Winter and Scales, 1963; Bishop et al, 2003). Winter's work was the basis for the concept of moist wound healing (Bryan, 2004; Jones, 2005). Subsequent to this early work there has been growing evidence in support of this idea with consistent supportive evidence presented in the literature from then to the current date with numerous laboratory, preclinical and clinical studies that provides evidence for the benefits of moist wound healing - see Table 1 (Junker et al, 2013; Souliotis et al, 2016). As a consequence wound care clinicians have embraced the

concept of moist wound healing which has been further developed to encompass wound bed preparation as a clinical concept evolved to aid healing (Butcher, 2010; Sibbald et al, 2015). Wound bed preparation is 'the management of a wound in order to accelerate endogenous healing or to facilitate the effectiveness of other therapeutic measures' (p. S1, Schultz et al, 2003; Falanga, 2000) and to enable clinicians to focus on optimising conditions at the wound bed in order to encourage the normal processes of healing (Deeth and Grothier, 2016; Snyder et al, 2016).

However the benefits of hydration in enabling wound healing progression has been somewhat overshadowed by the fact that a hydrated environment accompanied by the redolent inflammatory response occurs in chronic wounds and associated with high levels of MMPs causes maceration of the wound/peri-wound skin and interferes with the healing process. It is therefore important to note here that excessive fluid is not *per se* the cause of skin damage but it is the content of the fluid that is of major importance (Cutting and White, 2002; Rippon et al, 2016). The differences between the two are explained here.

#### Wound/peri-wound skin hydration as opposed to maceration

Wound healing and hydration: From the initial trauma, wounds are bathed in wound exudate that contains many components that enable the normal process of wound healing to proceed. Such components include water, electrolytes, nutrients, inflammatory mediators, white cells, protein-digesting enzymes (eg matrix metalloproteinases – MMPs), growth factors and waste products (Schultz et al, 2003). Wound healing is very dependent upon the level of hydration (Bishop et al, 2003) and hydration is purported to be the single most important external factor responsible for optimal healing (Atiyeh and Hayek, 2005). Table 1 summarises the evidence that has been obtained from literature that supports the use of moist wound treatment over dry. Ousey et al (2016) has recently undertaken a literature review that presents the case for wound hydration.

Wound healing and maceration: In chronic wounds exudate appears to have the opposite effect resulting in an aberrant healing process whereby its components debilitate healing. For example

over-production of MMPs (Caley et al, 2015; Gibson and Schultz, 2013) and neutrophil elastase (McDaniel et al, 2013; Wilgus et al, 2013; McCarty and Percival, 2013) which results in protein degradation in parallel with over-synthesis of inflammatory mediators that now prolong the inflammatory phase to the detriment of healing. As a consequence of both over-hydration and this biochemical wound milieu maceration occurs as a result which is not only damaging but a significant management challenge.

It is apparent therefore that maceration impedes healing, but that in presentation these conditions appear very similar. Table 2 compares the effects of hydration versus maceration on healing.

As a consequence moisture control in terms of wound exudate is of paramount importance especially in terms of managing its potential for damage (Chamanga, 2015). Thus a balance between enabling moist wound healing and preventing exudate damage (maceration) is vital (Jones, 2014). To this end advanced wound dressings have been designed specifically with the main aim fluid management and limiting the exposure of tissues to these destructive wound fluids (Sibbald et al, 2015; Vasconcelos and Cavaco-Paulo, 2011; Wiegand and Hipler, 2013; Wiegand et al, 2011; Edwards and Caston-Pierre, 2013).

However some wound dressings are poorer at managing wound exudate and preventing maceration than others. Figures 1 - 4 present diagrams that are representative of the processes that occur when wounds are treated with a) a new Hydro Responsive Wound Dressing (HRWD) and b) a standard (eg. a foam, hydrocolloid or hydrofibre) wound dressing that is not managing wound exudate to the detriment of healing and therefore contribute to wound/peri-wound maceration. A detailed account of the mechanisms of either hydration (aiding healing) or maceration (exacerbating healing) supports the diagrams supplemented by images exemplifying the different states of hydration and maceration. It is anticipated these diagrams will assist clinicians in being able to differentiate between hydration and maceration when used in conjunction with the standard wound assessment procedures. **Conclusion.** It is essential that clinical practitioners in wound care are able to understand and identify the differences between peri-wound maceration and that of 'normal' hydration in order to achieve optimal outcomes of healing. For example, newly formed (delicate) epithelial tissue can easily be mistaken for maceration as it often appears as pale white tissue at the wound edge. It is therefore important that the clinician takes into account the context in which suspected maceration occurs so that an accurate and differential diagnosis can be undertaken. This article has aimed to support this differentiation using clinical examples and diagrammatic representations of hydration/hyper-hydration versus maceration.

Table 1. Some advantages of moist wound treatment over dry wound treatment				
Effect	Experimental evidence	Clinical Evidence		
Up to 50% faster wound healing	Winter, 1962; Dyson et al, 1988	Varghese et al, 1986; Falanga, 1988; Madden et al, 1989; Rubio, 1991; Beam, 2008		
Faster wound contraction		Wigger-Alberti et al, 2009		
Enhanced and faster reepithelialisation	Eaglstein, 2001; Triller et al, 2012	Jones and Harding, 2007		
Generally increase cellular proliferation		Romanelli et al, 2004; Attinger et al, 2008; Harding, 2012		
Prolonged presence of growth factors and cytokines	Svensjö et al, 2000; Powers et al, 2013; Hackl et al, 2014			
Keratinocyte proliferation, fibroblast growth		Korting et al, 2011		
Promotes angiogenesis/revascularisation	Svensjö et al, 2000; Rusak and Rybak, 2013	Field and Kerstein, 1994; Dowsett and Ayello, 2004		
Greater quantity and quality of ECM	Dyson et al, 1992; Mosti, 2013			
Collagen synthesis	Chen et al, 1992; Leung et al, 2012			
Lower rate of infection		Hutchinson and Lawrence, 1991; Kannon and Garret, 1995; Kirsner et al, 2004; National Institute for Health and Care Excellence (NICE), 2008		
Cleansing/irrigation		Dulecki and Pieper, 2005; Hall, 2007; Tao et al, 2015		
Painless removal of the dressing without destroying newly formed tissue		Wiechula, 2003; Metzger, 2004; Coutts et al, 2008; Leaper et al, 2012		
Less scarring and better cosmetic results	Atiyeh et al, 2003; Tandara et al, 2007; O'Shaughnessy et al, 2009; Mustoe and Gurjala, 2011	Atiyeh et al, 2004; Metzger, 2004; Hoeksema et al, 2013		
Enhance autolytic debridement		Gray et al, 2005; King et al, 2014		
Decrease in initial donor site pain and improved donor site healing		Weber et al, 1995		

Table 2. Comparative effects Hydration vs Maceration				
Hydration	References	Maceration	References	
Beneficial to healing	Kruse et al, 2015	Delays healing	Cutting and White, 2002	
Aids debridement/cleansing	Powers et al, 2013	Increases slough and tissue damage	Ichikawa-Shigeta et al, 2014; Mugita et al, 2015	
Lowers risk of infection	Sarabahi, 2012	Increased tissue necrosis - higher risk of infection	Benbow and Stephens, 2010; Charlesworth et al, 2014	
Transient low grade dermatitis	Rietschel and Allen, 1977	High grade dermatitis, wet eczema	Gray and Weir, 2007; Colwell et al, 2011	
Less pain	Morgan and Hoelscher, 2000; Metzger, 2004	Increased discomfort, irritation pain and reduced QoL	Butcher, 2010; Dini et al, 2014	
Less scarring	Bolton et al, 2000; Benbow, 2008	Long term physiological changes in skin with associated tissue degradation	Mugita et al, 2015	
Lower cost	Kerstein, 1995; Metzger, 2004	Increased cost	Charlesworth et al, 2014	

Figure 1 a photograph of a wound in need of debridement correlating with a diagrammatic representation and explanation of pathological components of that wound KEY Damaging proteases / inflammatory cells **Sloughy Wound Sloughy Wound** Tissue debris Bacteria Slough Inflamed tissue Moist environment sc Dermis Dermis sc A (A) Epidermis Epidermis Wound bed covered with devitalised tissue/slough that contains tissue debris including bacteria (A). The sloughy surface acts as a barrier to epidermal movement across the wound bed (B) and requires debridement in order for this barrier to be removed. Lack of healing due also to presence of excessive wound bed proteases (C) as a result of an elevated tissue

be removed. Lack of healing due also to presence of excessive wound bed proteases (C) as a result of an elevated tissue inflammation brought on by the underlying wound aetiology and presence of high levels of tissue irritants (e.g., proteases) within the slough/devitalised tissue. The consequences of an immature wound bed is a lack of effective tissue/dermal responses (e.g., angiogenesis, (D)). *SC, stratum corneum* 

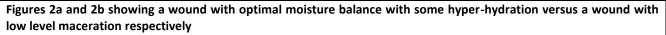

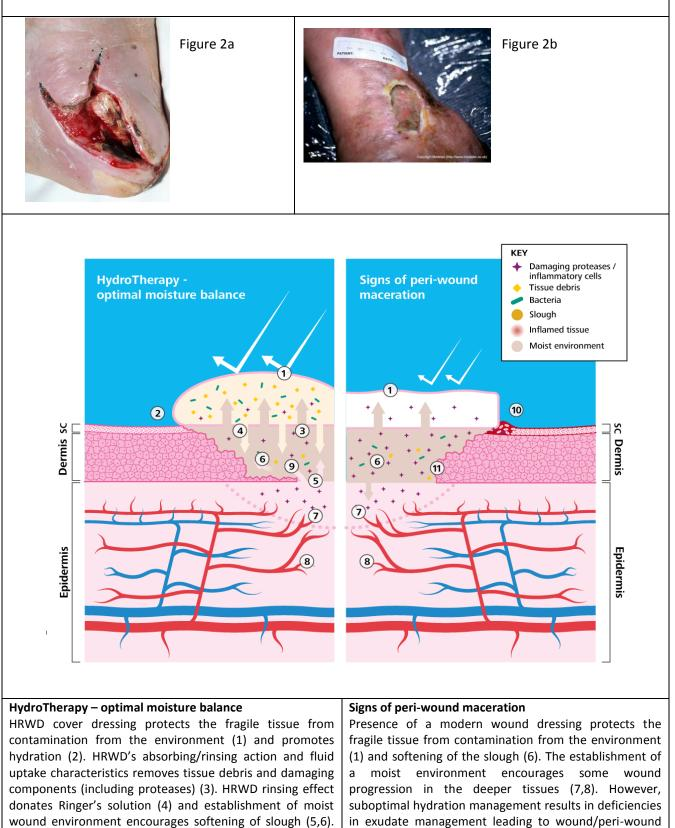

healthy

granulation

epithelialisation (9). SC, stratum corneum

tissue

formation

(8),

Optimal moisture levels encourages wound progression (7), tissue damage due to excessive proteases (e.g., MMPs). and Evidence of peri-wound skin maceration (10) with maceration-induced epidermal irritation hindering effective epidermal migration (11). SC, stratum corneum

Figures 3a and 3b showing a wound with optimal moisture balance with some hyper-hydration and healing/reepithelialisation versus a wound with erythema around wound and tissue damage/maceration at wound edges respectively

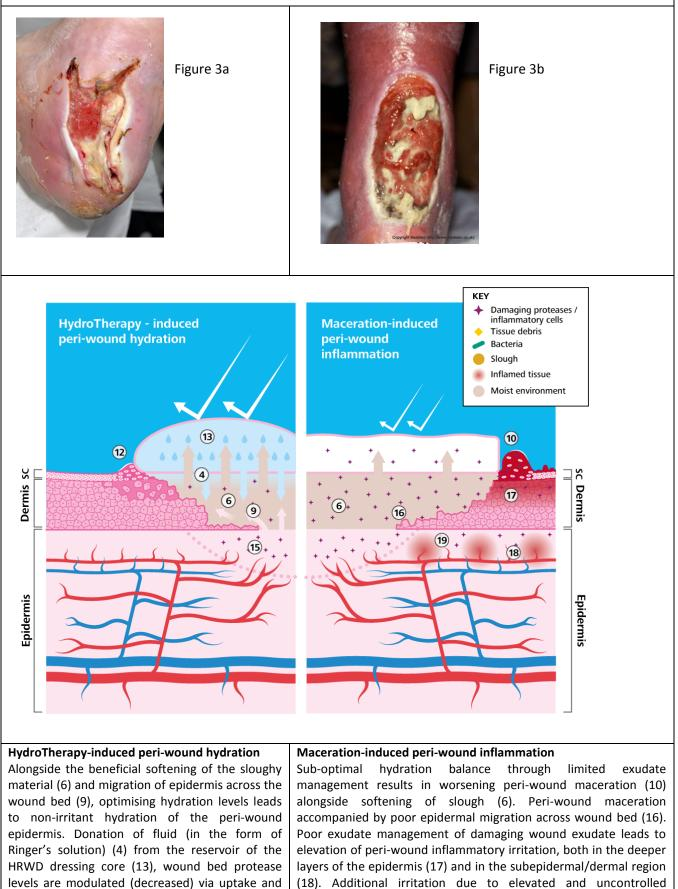

wound cleansing actions (15). SC, stratum

corneum

inflammatory cell-derived proteases (19). SC, stratum corneum

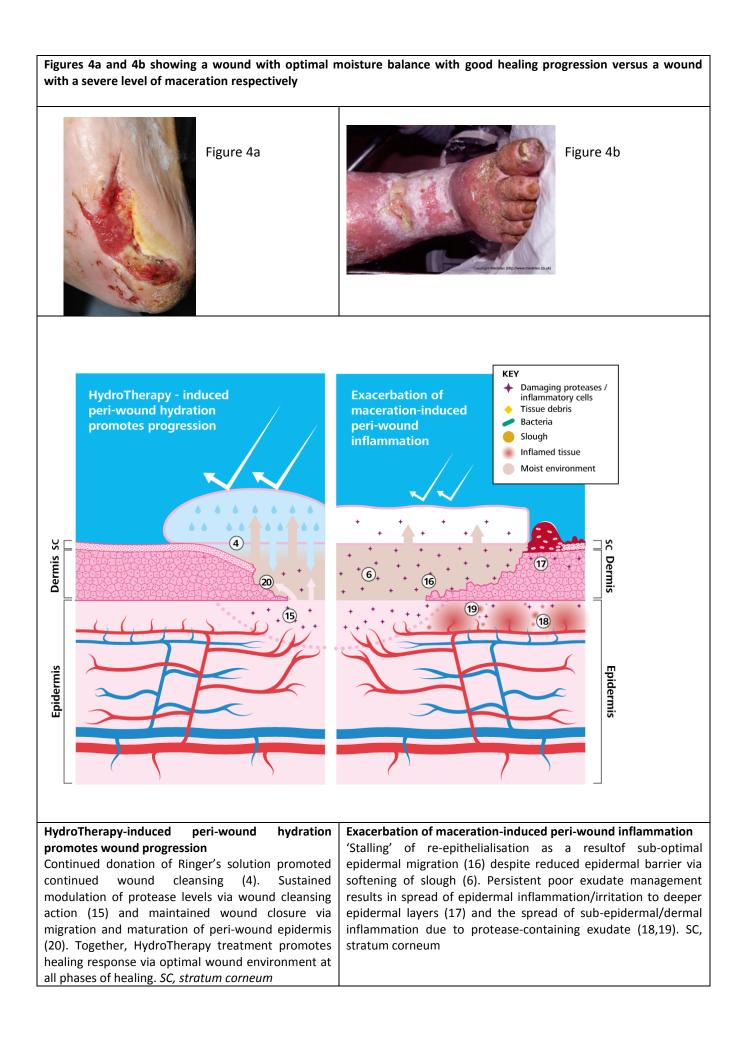

### REFERENCES

Atiyeh BS, El-Musa KA, Dham R (2003) Scar quality and physiologic barrier function restoration after moist and moist-exposed dressings of partial-thickness wounds. *Dermatol Surg* 29(1): 14–20

Atiyeh BS, Dham R, Costagliola M, Al-Amm CA, Belhaouari L (2004) Moist exposed therapy: an effective and valid alternative to occlusive dressings for postlaser resurfacing wound care. *Dermatol Surg* 30(1): 18–25

Atiyeh BS, Hayek SN (2005) Intérêt d'un onguent chinois (MEBO) dans le maintient local de l'humidité. *J Plaies Cicatrisation* 9: 7–11

Attinger CE, Janis JE, Steinberg J, Schwartz J, Al-Attar A, Couch K (2008) Clinical approach to wounds: debridement and wound bed preparation including the use of dressings and wound-healing adjuvants. *Plast Reconstr Surg* 117(7 Supplt): 72S–109S

Beam JW (2008) Occlusive dressings and the healing of standardized abrasions. *J Athl Train* 43(6): 600–7

Benbow M, Stevens J (2010) Exudate, infection and patient quality of life. *Br J Nurs* 19(20): S30, S32–6

Benbow M (2008) Selecting a method for wound debridement. MIMS Dermatol 4(2): 50-1

Bíró T, Harder J (2016) AMP-lification of wound healing. Exp Dermatol 28(8): 592–3

Bishop SM, Walker M, Rogers AA, Chen WYJ (2003) Importance of moisture balance at the wounddressing interface. *J Wound Care* 12(4): 125–8

Bolton LL, Monte K, Pirone LA (2000) Moisture and healing: beyond the jargon. *Ostomy Wound Manage* 46(1A Supplt): 51S–62S Bryan J (2004) Moist wound healing: a concept that changed our practice. *J Wound Care* 13(6): 227–8

Butcher M (2010) Moist wound healing, exudate and management of the wound bed. *J Wound Care* 19(Supplt. 1): 10–3

Caley MP, Martins VLC, O'Toole EA (2015) Metalloproteinases and wound healing. *Adv Wound Care* (*New Rochelle*) 4(4): 225–34

Chamanga E (2015) Effectively managing wound exudate. *Br J Community Nurs* Supplt Wound Care: S8, S10

Charlesworth B, Pilling C, Chadwick P, Butcher M (2014) Dressing-related trauma: clinical sequelae and resource utilization in a UK setting. *Clinicoecon Outcomes Res* 6: 227–39

Chen WYJ, Rogers AA, Lydon MJ (1992) Characterization of biologic properties of wound fluid collected during early stages of wound healing. *J Invest Dermatol* 99(5): 559–64

Colwell JC, Ratliff CR, Goldberg, M et al (2011) MASD part 3: peristomal moisture-associated dermatitis and periwound moisture-associated dermatitis: a consensus. *J Wound Ostomy Continence Nurs* 38(5): 541–53

Coutts P, Woo KY, Bourque S (2008) Treating patients with painful chronic wounds. *Nurs Stand* 23(10): 42–46

Cutting KF, White RJ (2002) Maceration of the skin and wound bed 1: Its nature and causes. *J Wound Care* 11(7): 275–8

Deeth M, Grothier L (2016) Wound bed preparation: a survey of general nurses' understanding. *Br J Nurs* 25(12): S66–70

Dini V, Barbanera S, Romanelli M (2014) Quantitative evaluation of maceration in venous leg ulcers by transepidermal water loss (TEWL) measurement. *Int J Low Extrem Wounds* 13(2): 116–9 Dowsett C, Ayello E (2004) TIME principles of chronic wound bed preparation and treatment. *Br J Nurs* 13(15): S16–23

Dulecki M, Pieper B (2005) Irrigating simple acute traumatic wounds: a review of the current literature. *J Emerg Nurs* 31(2): 156–60

Dyson M, Young S, Pendle CL, Webster DF, Lang SM (1988) Comparison of the effects of moist and dry conditions on dermal repair. *J Invest Dermatol* 91(5): 434–9

Dyson M, Young SR, Hart J, Lynch JA, Lang S (1992) Comparison of the effects of moist and dry conditions on the process of angiogenesis during dermal repair. *J Invest Dermatol* 99(6): 729–33

Eaglstein WH (2001) Moist wound healing with occlusive dressings: a clinical focus. *Dermatol Surg* 27(2): 175–82

Edwards JV, Caston-Pierre S (2013) Citrate-linked keto- and aldo-hexose monosaccharide cellulose conjugates demonstrate selective human neutrophil elastase-lowering activity in cotton dressings. *J Funct Biomater* 4(2): 59–73

El-Sharkawy AM, Sahota O, Lobo DN (2015) Acute and chronic effects of hydration status on health. *Nutr Rev* 73(Supplt 2): 97–109

Falanga V (1988) Occlusive wound dressings. Why, when, which? *Arch Dermatol* 124(6): 872–7 Falanga V (2000) Classifications for wound bed preparation and stimulation of chronic wounds. *Wound Repair Regen* 8(5): 347–52

Field CK, Kerstein MD (1994) Overview of wound healing in a moist environment. *Am J Surg* 167(1A): 2S–6S

Gibson DJ, Schultz GS (2013) Molecular wound assessments: matrix metalloproteinases. Adv Wound Care (New Rochelle) 2(1): 18–23

Gray M, Weir D (2007) Prevention and treatment of moisture-associated skin damage (maceration) in the periwound skin. *J Wound Ostomy Continence Nurs* 34(2): 153–7

Gray D, White R, Cooper P, Kingsley A (2005) Using the wound healing continuum to identify treatment objectives. Applied Wound Management supplement. Part 2. *Wounds UK* 1(2 Supplt): S9–14

Hackl F, Kiwanuka E, Philip J, et al (2014) Moist dressing coverage supports proliferation and migration of transplanted skin micrografts in full-thickness porcine wounds. *Burns* 40(2): 274–80 Hall S (2007) A review of the effect of tap water versus normal saline on infection rates in acute traumatic wounds. *J Wound Care* 16(1): 38–41

Harding K (2012) Assessing and managing a moist wound environment. *Consultant 360* 52(3) Available online: www.consultant360.com/article/assessing-and-managing-moist-woundenvironment (accessed July 2016)

Hoeksema H, De Vos M, Verbelen J, Pirayesh A, Monstrey S (2013) Scar management by means of occlusion and hydration: a comparative study of silicones versus a hydrating gel-cream. *Burns* 39(7): 1437–48

Hutchinson JJ, Lawrence JC (1991) Wound infection under occlusive dressings. *J Hosp Infect* 17(2): 83–94

Ichikawa-Shigeta Y, Sugama J, Sanada H, et al (2014) Physiological and appearance characteristics of skin maceration in elderly women with incontinence. *J Wound Care* 23(1): 18–9, 22–3, 26

Jones V, Harding K (2007) Moist wound healing: optimizing the wound environment. In: Krasner DL, Rodeheaver GT, Sibbald RG, eds. (2007) Chronic Wound Care: A Clinical Sourcebook for Healthcare Professionals 4th ed., HMP Communications, Malvern, PA, USA, 2007:199–204 Jones J (2005) Winter's concept of moist wound healing: a review of the evidence and impact on clinical practice. *J Wound Care* 14(6): 273–6

Jones ML (2014) An introduction to absorbent dressings. *Br J Community Nurs* Supplt Wound Care: S28–30

Junker JP, Kamel RA, Caterson EJ, Eriksson E (2013) Clinical impact upon wound healing and inflammation in moist, wet, and dry environments. *Adv Wound Care (New Rochelle)* 2(7): 348–56

Kannon GA, Garrett AB (1995) Moist wound healing with occlusive dressings. A clinical review. Dermatol Surg 21(7): 583–90

Kerstein MD (1995) Moist wound healing: the clinical perspective. *Ostomy Wound Manage* 41(7A Supplt): 37S–44S

King A, Stellar JJ, Blevins A, Shah KN (2014) Dressings and products in pediatric wound care. *Adv Wound Care (New Rochelle)* 3(4): 324–34

Kirsner RS, Martin LK, Drosou A (2004) Wound microbiology and the use of antibacterial agents. In: Rovee DT, Maibach HI, eds (2004) The Epidermis in Wound Healing. CRC Press, Boca Raton, USA: 155–182

Korting HC, Schöllmann C, White RJ (2011) Management of minor acute cutaneous wounds: importance of wound healing in a moist environment. *J Eur Acad Dermatol Venereol* 25(2): 130–7

Kruse CR, Nuutila K, Lee CCY, et al (2015) The external microenvironment of healing skin wounds. Wound Repair Regen 23(4): 456–64

Leaper DJ, Schultz G, Carville K, Fletcher J, Swanson T, Drake R (2012) Extending the TIME concept: what have we learned in the past 10 years? *Int Wound J* 9(Supplt 2): 1–19

Leung A, Crombleholme TM, Keswani SG (2012) Fetal wound healing: implications for minimal scar formation. *Curr Opin Pediatr* 24(3): 371–8

Madden MR, Nolan E, Finkelstein JL, et al (1989) Comparison of an occlusive and semi-occlusive dressing and the effect of the wound exudate upon keratinocyte proliferation. *J Trauma* 29(7): 924–31

McCarty SM, Percival SL (2013) Proteases and delayed wound healing. *Adv Wound Care (New Rochelle)* 2(8): 438–47

McDaniel JC, Roy S, Wilgus TA (2013) Neutrophil activity in chronic venous leg ulcers – a target for therapy? *Wound Repair Regen* 21(3): 339–51

Metzger S (2004) Clinical and financial advantages of moist wound management. *Home Healthc Nurse* 22(9): 586–90

Morgan D, Hoelscher J (2000) Pulsed lavage: promoting comfort and healing in home care. *Ostomy Wound Manage* 46(4): 44–9

Mosti G (2013) Wound care in venous ulcers. Phlebology 28(Supplt 1): 79-85

Mugita Y, Minematsu T, Huang L, et al (2015) Histopathology of incontinence-associated skin lesions: inner tissue damage due to invasion of proteolytic enzymes and bacteria in macerated rat skin. *PLoS One* 10(9): e0138117

Mustoe TA, Gurjala A (2011) The role of the epidermis and the mechanism of action of occlusive dressings in scarring. *Wound Repair Regen* 19(Supplt 1): S16–21

National Institute for Health and Care Excellence (NICE) (2008) Surgical site infection prevention and treatment of surgical site infection. RCOG Press, London

O'Shaughnessy KD, De La Garza M, Roy NK, Mustoe TA (2009) Homeostasis of the epidermal barrier layer: a theory of how occlusion reduces hypertrophic scarring. *Wound Repair Regen* 17(5): 700–8

Ousey K, Cutting KF, Rogers AA, Rippon MG (2016) The importance of hydration in wound healing: reinvigorating the clinical perspective. *J Wound Care* 25(3):122, 124–30

Pohorille A, Pratt LR (2012) Is water the universal solvent for life? *Orig Life Evol Biosph* 42(5): 405–9 Powers JG, Morton LM, Phillips TJ (2013) Dressings for chronic wounds. *Dermatol Ther* 26(3): 197– 206

Rietschel RL, Allen AM (1977) Effects of prolonged continuous exposure of human skin to water: a reassessment. *J Invest Dermatol* 68(2): 79–81

Rippon MG, Ousey K, Cutting KF (2016) Wound healing and hyper-hydration: a counterintuitive model. *J Wound Care* 25(2): 68, 70–5

Romanelli M, Mastronicola D, Gaggio G (2004) Noninvasive physical measurements of wound healing. In: Rovee DT, Maibach HI, eds (2004) The Epidermis in Wound Healing. CRC Press, Boca Raton, USA: 125–140

Rosińczuk J, Taradaj J, Dymarek R, Sopel M (2016) Mechanoregulation of wound healing and skin homeostasis. *Biomed Res Int* 2016: 3943481

Rubio PA (1991) Use of semiocclusive, transparent film dressings for surgical wound protection: experience in 3637 cases. *Int Surg* 76(4): 253–4

Rusak A, Rybak Z (2013) [New directions of research related to chronic wound healing]. *Polim Med* 43(3):199–204

Sarabahi S (2012) Recent advances in topical wound care. Indian J Plast Surg 45(2): 379-87

Schultz GS, Sibbald RG, Falanga V, et al (2003) Wound bed preparation: a systematic approach to wound management. *Wound Repair Regen* 11(Supplt 1): S1–28

Sibbald RG, Elliott JA, Ayello EA, Somayaji R (2015) Optimizing the moisture management tightrope with Wound Bed Preparation 2015©. *Adv Skin Wound Care* 28(10): 466–76

Snyder RJ, Fife C, Moore Z (2016) Components and quality measures of DIME (Devitalized tissue, Infection/inflammation, Moisture balance, and Edge preparation) in wound care. *Adv Skin Wound Care* 29(5): 205–15

Souliotis K, Kalemikerakis I, Saridi M, Papageorgiou M, Kalokerinou A (2016) A cost and clinical effectiveness analysis among moist wound healing dressings versus traditional methods in home care patients with pressure ulcers. *Wound Repair Regen* 24(3): 596–601

Svensjö T, Pomahac B, Yao F, Slama J, Eriksson E (2000) Accelerated healing of full-thickness skin wounds in a wet environment. *Plast Reconstr Surg* 106(3): 602–12

Tandara AA, Kloeters O, Mogford JE, Mustoe TA (2007) Hydrated keratinocytes reduce collagen synthesis by fibroblasts via paracrine mechanisms. *Wound Repair Regen* 15(4): 497–504

Tao Q, Ren J, Ji Z, Wang B, Zheng Y, Li J (2015) Continuous topical irrigation for severely infected wound healing. *J Surg Res* 198(2): 535–40

Triller C, Huljev D, Smrke DM (2012) [Application of modern wound dressings in the treatment of chronic wounds]. *Acta Med Croatica* 66 Supplt 1: 65–70

Varghese MC, Balin AK, Carter DM, Caldwell D (1986) Local environment of chronic wounds under synthetic dressings. *Arch Dermatol* 122(1): 52–7

Vasconcelos A, Cavaco-Paulo A (2011) Wound dressings for a proteolytic-rich environment. *Appl Microbiol Biotechnol* 90(2): 445–60

Verdier-Sévrain S, Bonté F (2007) Skin hydration: a review on its molecular mechanisms. *J Cosmet Dermatol* 6(2): 75–82

Weber RS, Hankins P, Limitone E, et al (1995) Split-thickness skin graft donor site management. A randomized prospective trial comparing a hydrophilic polyurethane absorbent foam dressing with a petrolatum gauze dressing. *Arch Otolaryngol Head Neck Surg* 121(10): 1145–9

Wiechula R (2003) The use of moist wound-healing dressings in the management of split-thickness skin graft donor sites: a systematic review. *Int J Nurs Pract* 9(2): S9–17

Wiegand C, Hipler UC (2013) A superabsorbent polymer-containing wound dressing efficiently sequesters MMPs and inhibits collagenase activity in vitro. *J Mater Sci Mater Med* 24(10): 2473–8

Wiegand C, Abel M, Ruth P, Hipler UC (2011) Superabsorbent polymer-containing wound dressings have a beneficial effect on wound healing by reducing PMN elastase concentration and inhibiting microbial growth. *J Mater Sci Mater Med* 22(11): 2583–90

Wigger-Alberti W, Kuhlmann M, Ekanayake S, Wilhelm D (2009) Using a novel wound model to investigate the healing properties of products for superficial wounds. *J Wound Care* 18(3): 123–31

Wilgus TA, Roy S, McDaniel JC (2013) Neutrophils and wound repair: positive actions and negative reactions. *Adv Wound Care (New Rochelle)* 2(7): 379–88

Winter GD (1962) Formation of the scab and the rate of epithelialization of superficial wounds in the skin of the young domestic pig. *Nature* 193: 293–4

Winter GD (1963) Effect of air exposure and occlusion on experimental human skin wounds. *Nature* 200: 378–9

Winter GD, Scales JT (1963) Effect of air drying and dressings on the surface of a wound. *Nature* 197: 91–2